Fig. 363.



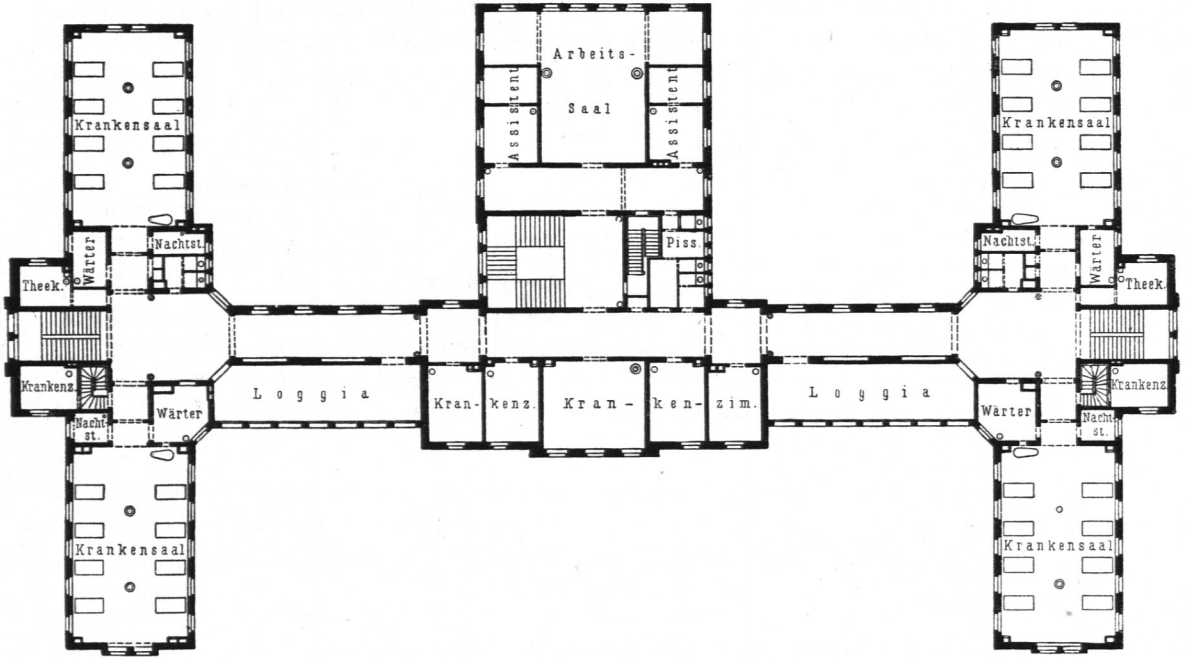

II. Obergechofs.

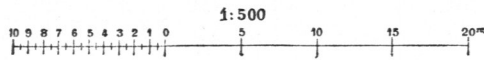

Fig. 364.



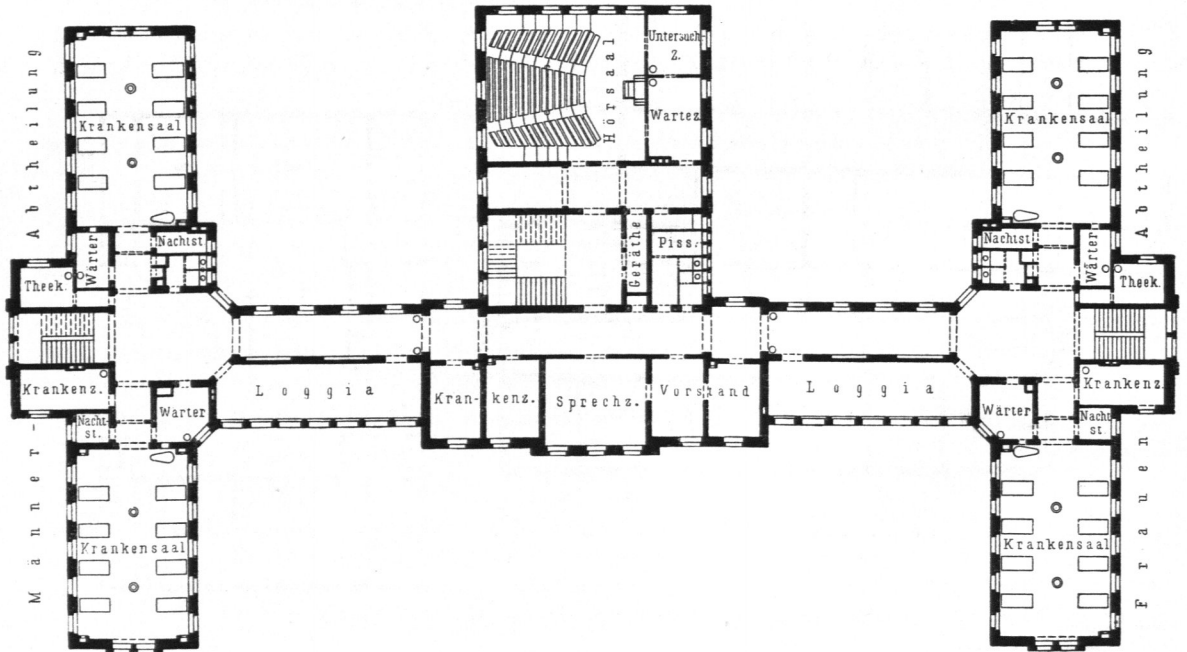

I. Obergechofs.

Innere Klinik der Univerfität zu Tübingen<sup>338</sup>).

Arch.: Koch.